

B Ghaye – A Desir

F, 27 ans

Toux



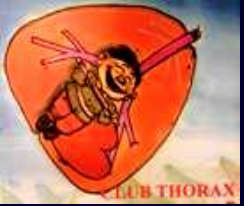

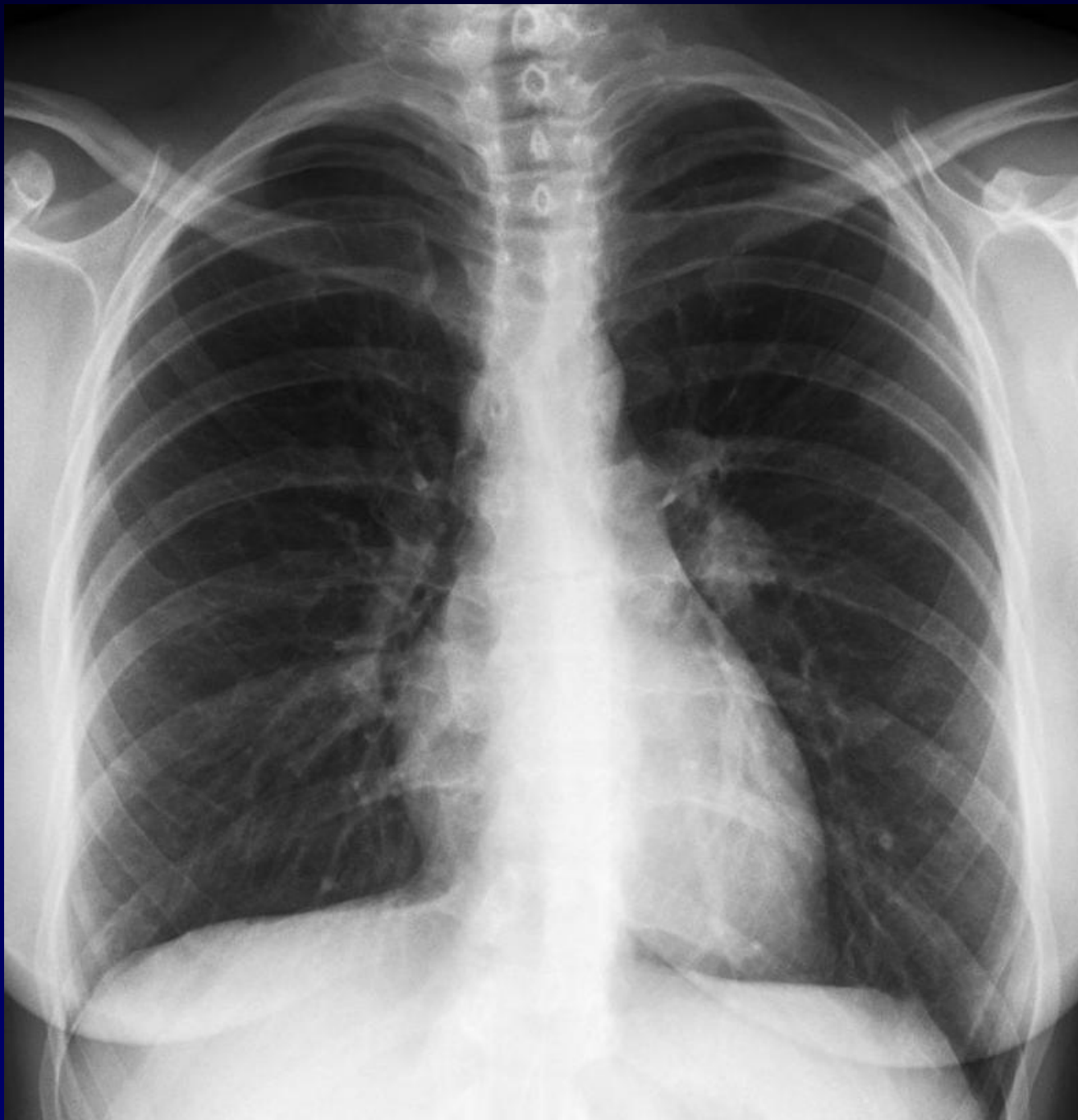

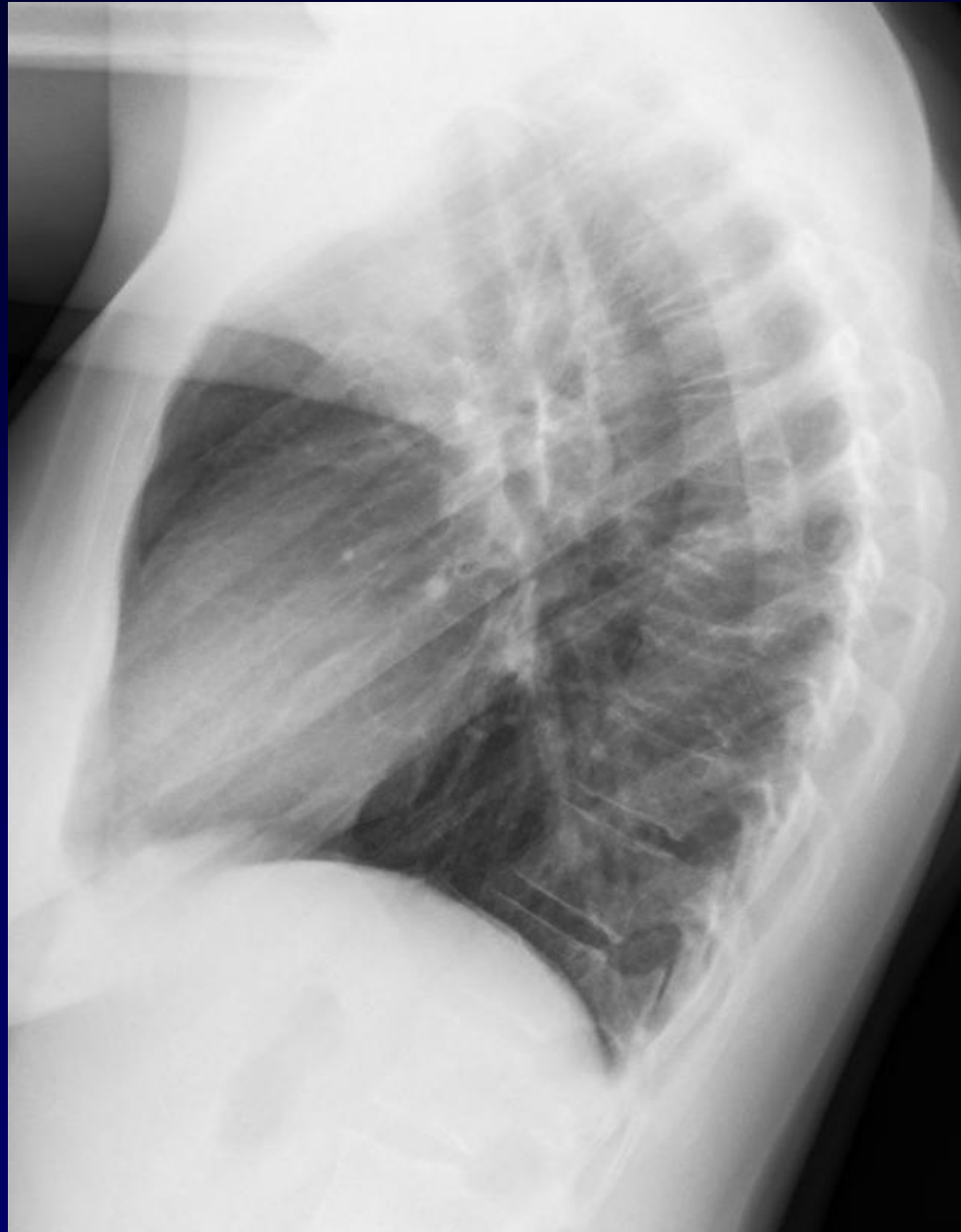

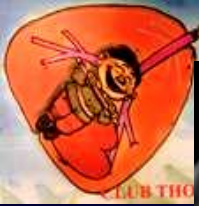

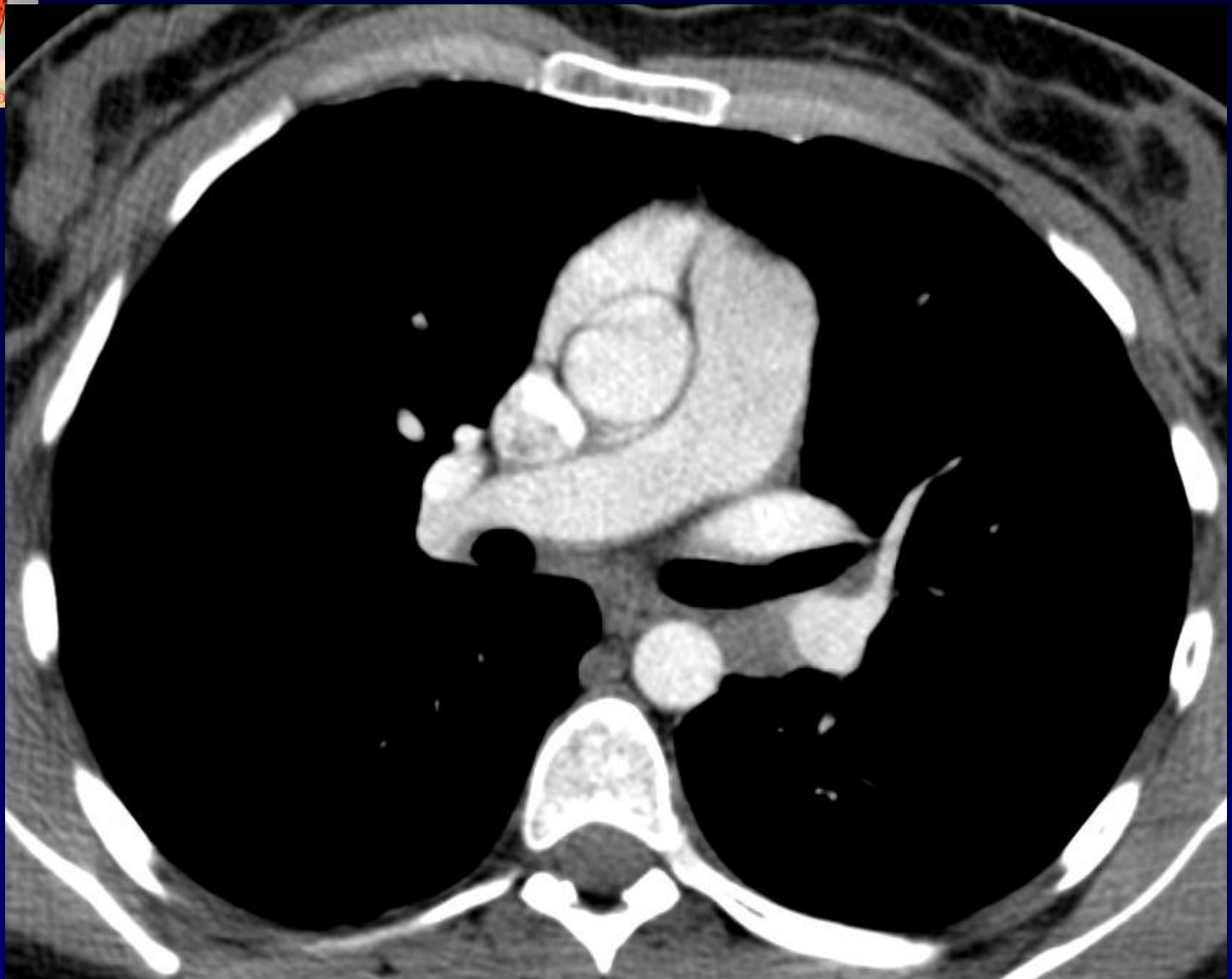

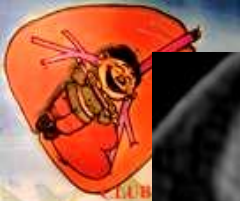

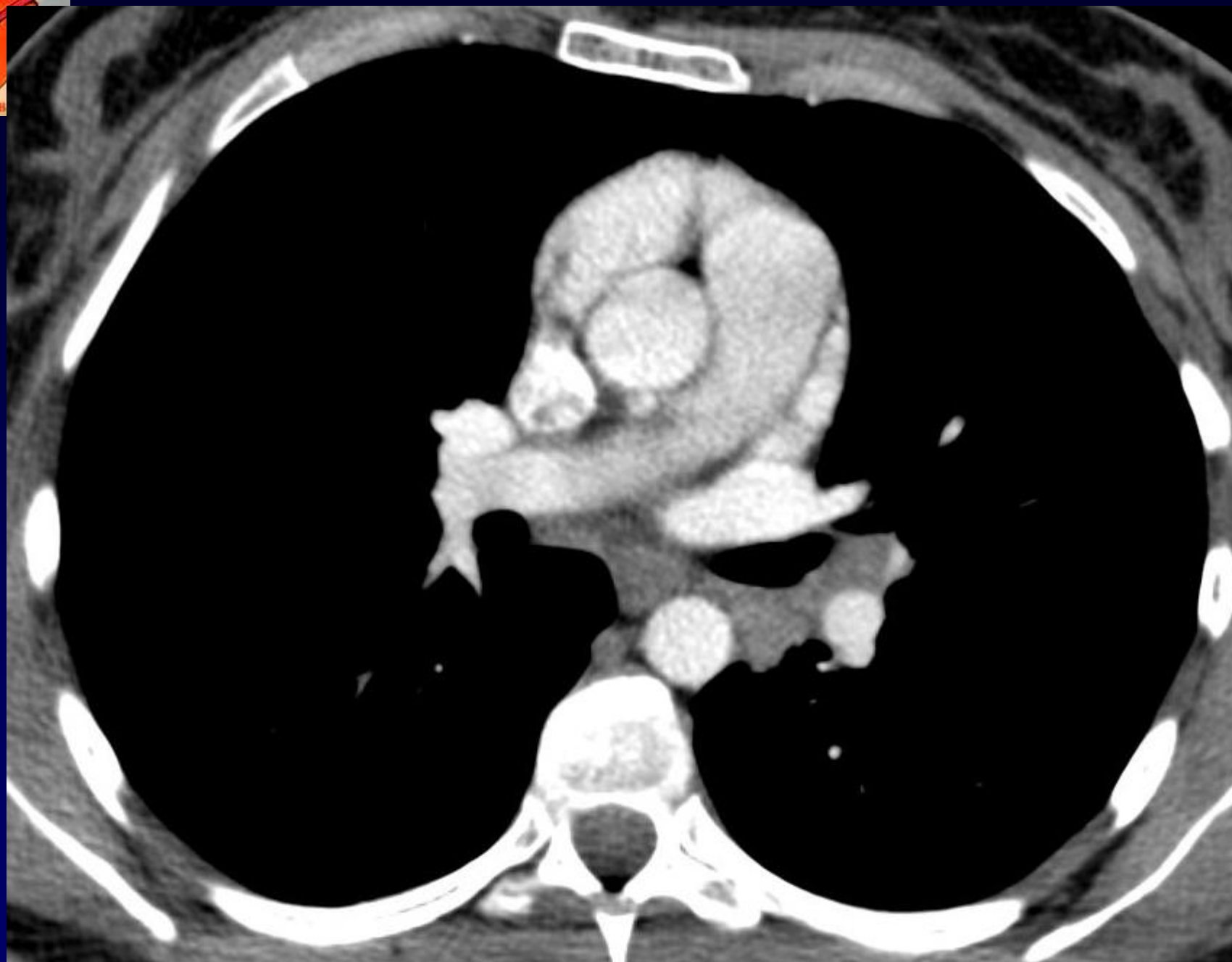

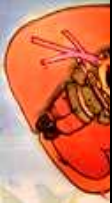

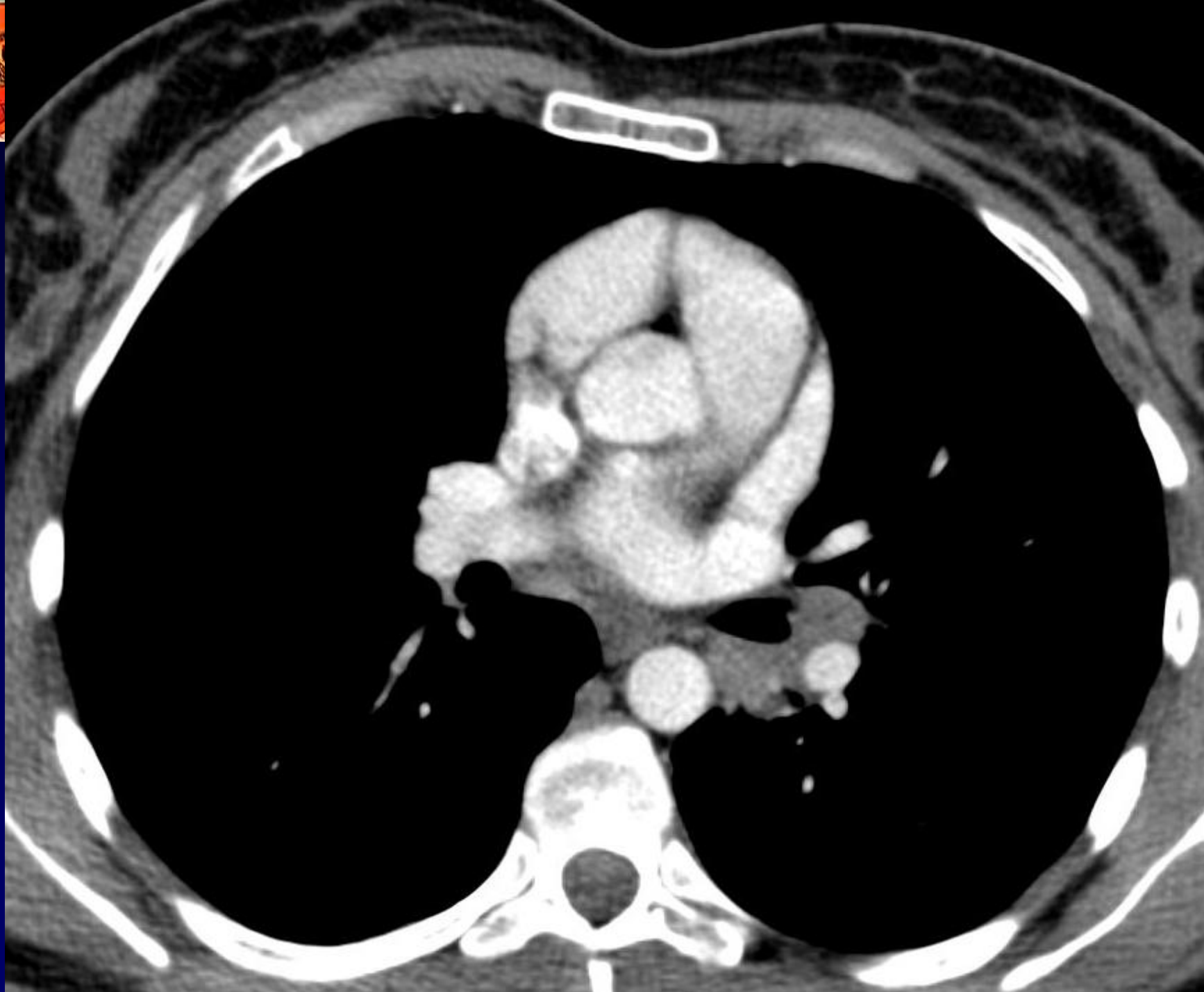

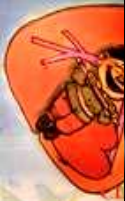

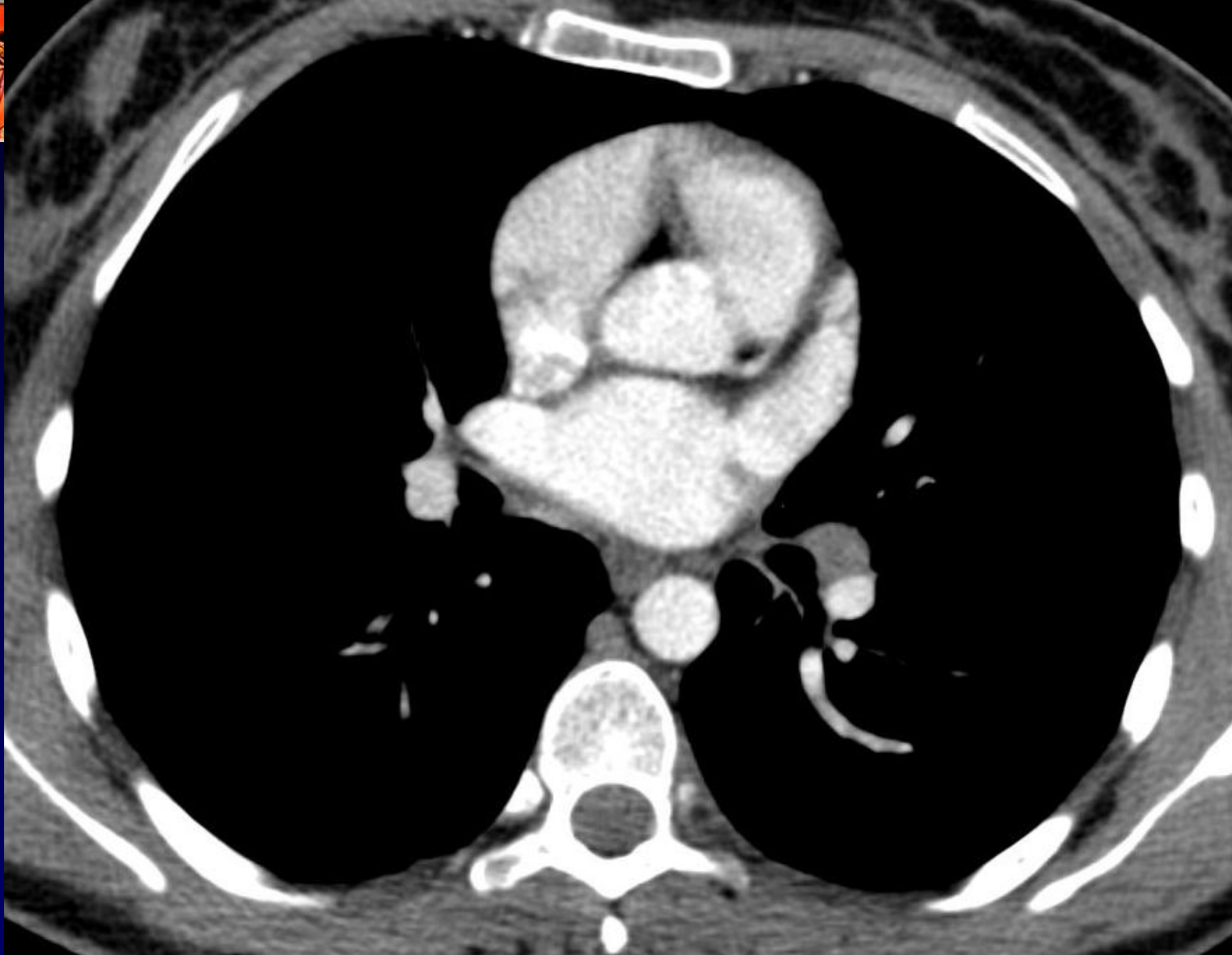

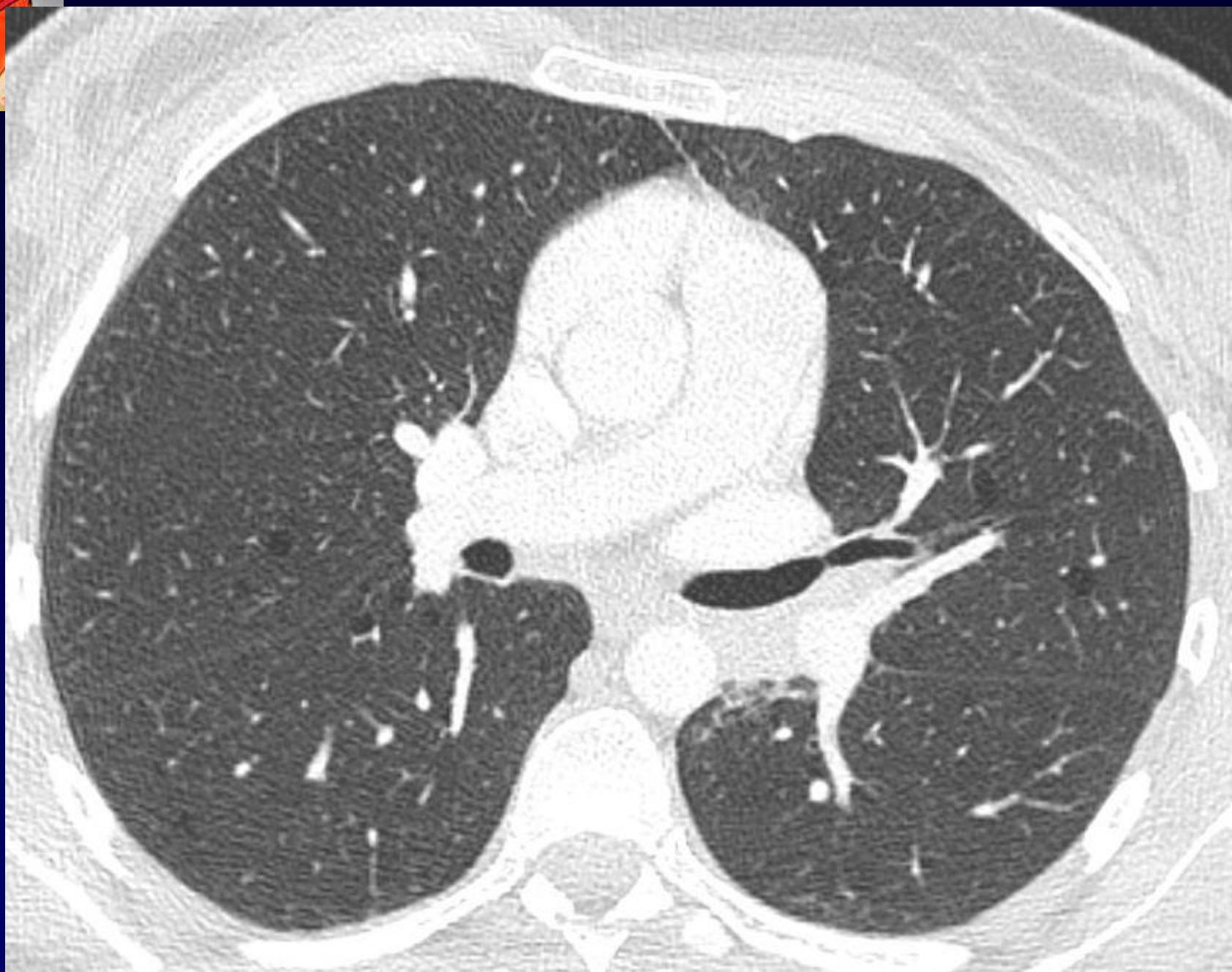

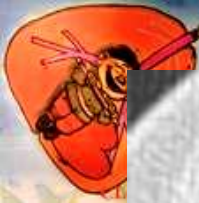

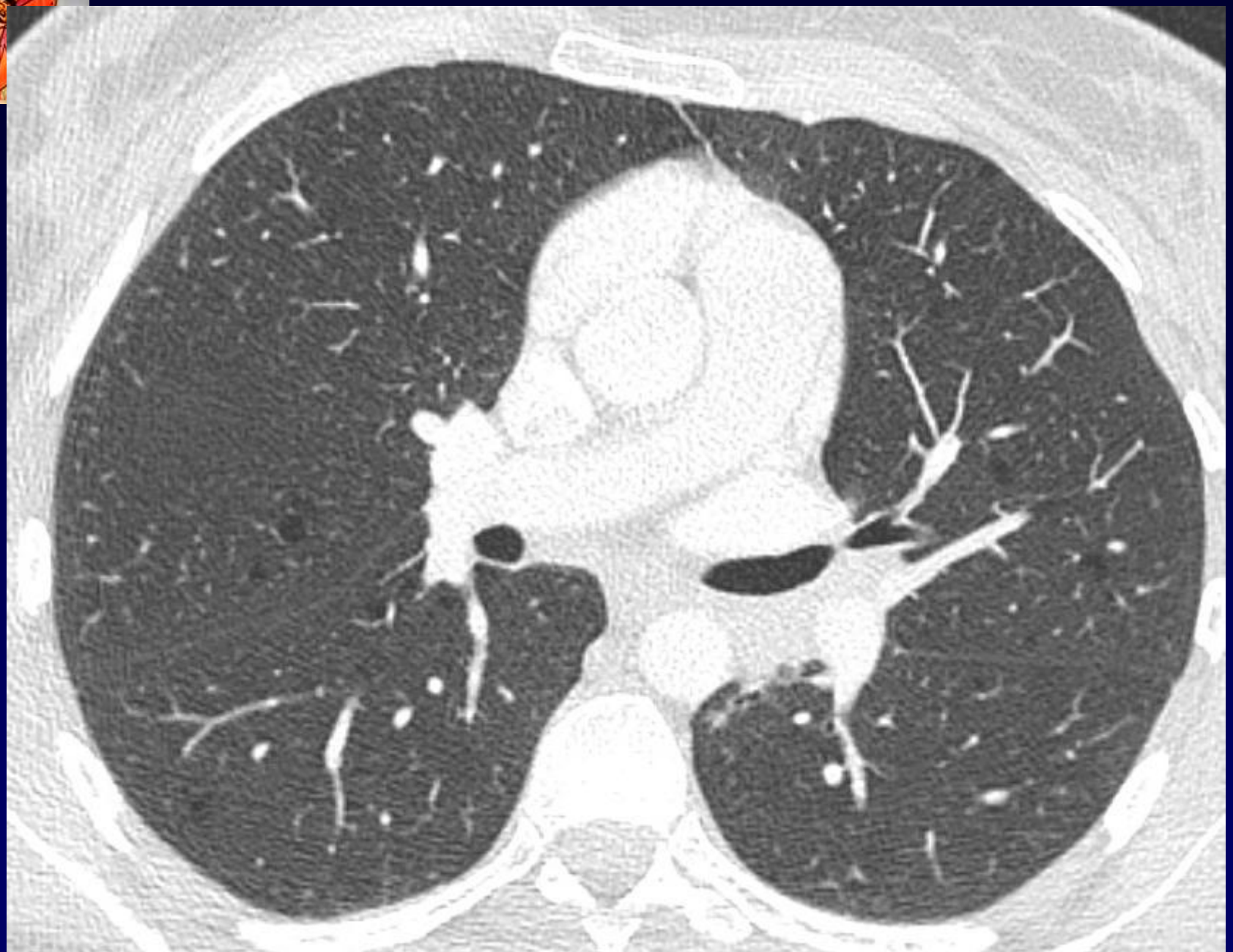

Diagnostic ?



Diagnostic ?

Tuberculose ganglionnaire

TB retrouvée chez deux frères

**Positivité secondaire de
l'intradermo**



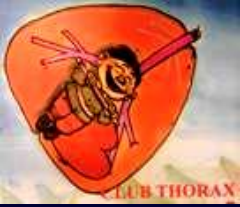

Majoration adénopathie hilare unilatérale

- Fréquent
 - Tumeur bronchogénique
 - Métastases
 - Infectieux: BK primaire, histoplasmoses,...
- Rare
 - Sarcoidose
 - Castelman
 - Lymphome